## Safety Measures in Hip Arthroscopy and Their Efficacy in Minimizing Complications: A Systematic Review of the Evidence

Asheesh Gupta, M.D., John M. Redmond, M.D., Jon E. Hammarstedt, B.S., Leslie Schwindel, M.D., and Benjamin G. Domb, M.D.

**Purpose:** The purpose of this systematic review was to evaluate the literature to determine complications of hip arthroscopy, with a secondary focus on how to minimize complications and risks. Methods: Two independent reviewers performed a search of PubMed for articles that contained at least 1 of the following terms: complications and hip arthroscopy, hip impingement, femoral acetabular impingement and complications, or femoroacetabular impingement (FAI) and complications. The search was limited to articles published between 1999 and June 2013. An additional search was performed for articles evaluating techniques on how to minimize complications. Results: We identified 81 studies (5,535 patients; 6,277 hips). The mean age was 35.48 years, and the mean body mass index was 25.20 kg/m<sup>2</sup>. Of the participants, 52% were male and 48% were female. The majority of studies were Level IV Evidence (63%). A total of 285 complications were reported, for an overall rate of 4.5%. There were 26 major complications (0.41%) and a 4.1% minor complication rate. The overall reoperation rate was 4.03%. A total of 94 hips underwent revision arthroscopy. Regarding open procedures, 150 patients (93%) underwent either total hip arthroplasty or a hip resurfacing procedure. The conversion rate to total hip arthroplasty or a resurfacing procedure was 2.4%. Conclusions: Overall, primary hip arthroscopy is a successful procedure with low rates of major (0.41%) and minor (4.1%) complications. The reoperation rate was 4.03% in our review. There is admittedly a learning curve to performing hip arthroscopy, and we present a systematic review of the complications and how to minimize these complications with careful technique and planning. **Level of Evidence:** Level IV, systematic review of Level II to V studies.

The concept of femoroacetabular impingement (FAI) was first described by Ganz and colleagues<sup>1</sup> in 1999. Our understanding of this pathology was further enhanced by the development of open surgical hip dislocation techniques described shortly after in 2001.<sup>2</sup> Operative management has included surgical hip dislocation in conjunction with femoral head

http://dx.doi.org/10.1016/j.arthro.2014.04.103

osteoplasty, acetabuloplasty, and addressing any chondral and labral pathology. Alternatively, arthroscopic procedures to treat FAI have also gained popularity.<sup>3-8</sup> Because increasing interest has been directed to the diagnosis and treatment of hip pathology, the development of hip arthroscopy has gained recognition for treating both intra- and extra-articular causes. Although the number of hip arthroscopy procedures performed in the United States is increasing rapidly,<sup>9</sup> this procedure is not without risks and complications. Complications described in the literature include iatrogenic chondrolabral injury, heterotopic ossification, traction neurapraxia, nerve injury related to portal placement, iatrogenic instability resulting in subluxation/dislocation, extravasation of fluid into the intraabdominal and intrathoracic compartments, femoral neck fracture, thromboembolic disease, and death.<sup>10-22</sup> Clarke et al.<sup>18</sup> published 1 of the first prospective series of patients in which complication rates in hip arthroscopy were evaluated. They included 1,054 patients in their study and found an overall complication rate of 1.4%. They reported 1 major complication: septic

American Hip Institute, Westmont (A.G., J.M.R., J.H., B.G.D.); University of Illinois-Chicago, Department of Orthopaedics (L.S.), Chicago; Loyola University Stritch School of Medicine, Maywood (B.G.D.); and Hinsdale Orthopaedics (B.G.D.), Westmont, Illinois, U.S.A.

The authors report the following potential conflict of interest or source of funding: B.G.D. receives support from Arthrex, Pacira, MAKO Surgical, American Hip Institute, Breg, MedWest, Allegheny Technologies Incorporated, Orthomerica, DJO Global, Stryker. Salary support paid to Christine E. Stake from American Hip Institute. B.G.D. is the Medical Director of the American Hip Institute and a member of the AANA Learning Committee.

Received February 21, 2014; accepted April 23, 2014.

Address correspondence to Benjamin G. Domb, M.D., 1010 Executive Court, Suite 250, Westmont, IL 60559. E-mail: drdomb@americanhipinstitute.org © 2014 by the Arthroscopy Association of North America 0749-8063/14151/\$36.00

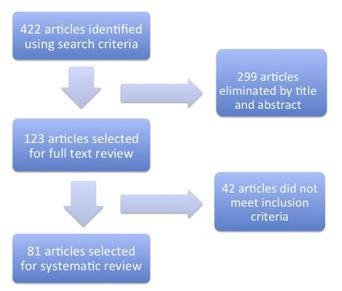

Fig 1. Algorithm for selecting articles from PubMed.

arthritis. In the most comprehensive study of complications to date, Harris et al.<sup>23</sup> conducted a systematic review looking at complications and reoperations during and after hip arthroscopy. They reviewed 92 studies (>6,000 patients) and found the rates of major and minor complications to be 0.58% and 7.5%, respectively. To date, no study has evaluated the efficacy of various safety measures in hip arthroscopy that may help reduce complication rates.

The purpose of this systematic review was to evaluate the literature on complications of hip arthroscopy, with a secondary focus on evaluating the literature for techniques on how to minimize these complications and risks.

#### Methods

Two independent reviewers performed a search of PubMed for articles that contained at least 1 of the following terms: complications and hip arthroscopy, hip impingement, femoral acetabular impingement and complications, or femoroacetabular impingement (FAI) and complications. The search was limited to articles that were published between 1999 and June 2013. These dates were chosen in accordance with the first description of FAI in the literature.<sup>1</sup> In addition, reference lists from the relevant articles were retrieved to identify any additional studies of interest. We focused on studies that reported complications of hip arthroscopy. Secondarily, we also performed a search for studies evaluating safety measures that may minimize these complications. By use of this search method, 81 articles were found. All studies were reviewed by both reviewers. Full-text publications were obtained for relevant studies that had the potential to meet our inclusion criteria: (1) documented complications after hip arthroscopy, (2) Level of Evidence II through V, and (3)

written in English. Articles were excluded if they did not include any documentation of complications after hip arthroscopy or were basic science studies, review articles, technique papers, and studies including nonarthroscopic procedures.

## Results

We identified 81 studies (5,535 patients; 6,277 hips) (Fig 1). Table 1 presents the demographic information. The mean age was 35.48 years, and the mean body mass index was 25.20 kg/m<sup>2</sup>. Of the participants, 52% were male and 48% were female. The majority of studies were Level IV evidence (63%). Regarding positioning, 52% of patients were placed in the supine position and 48% in the lateral position. Preoperative diagnoses are shown in Table 2. The most common preoperative diagnosis was FAI, in 2,300 hips (37%). The next most common was labral pathology, in 1,520 patients (25%).

## Complications

A total of 285 complications were reported, for an overall complication rate of 4.5% (Table 3). There were a total of 26 major complications (0.41%) and a minor complication rate of 4.1%. The most common minor complication was the occurrence of postoperative neurapraxia (104 hips), followed by the formation of heterotopic ossification (49 hips). Iatrogenic cartilage scuffing or labral penetration developed in 24 hips (0.38%) in our review. The most common major complication was abdominal fluid extravasation (13 hips), followed by instrument breakage (11 hips).

#### Reoperations

The overall reoperation rate was 4.03%, as presented in Table 4. A total of 94 hips underwent revision arthroscopy, with a large proportion (81%) of those hips

Table 1. Demographic Data

	Data
No. of studies analyzed	81
Level of Evidence [n (%)]	
П	3 (4)
III	8 (10)
IV	53 (63)
V	17 (21)
Participants [n (%)]	
Male	2,883 (52)
Female	2,652 (48)
No. of hips	6,277
Mean age (yr)	35.48
Mean body mass index (kg/m <sup>2</sup> )	25.20
Mean follow-up (mo)	22.90
Mean operative time (min)	94.96
Mean traction time (min)	45.78
Position [n (%)]	
Supine	3,316 (52)
Lateral	3,039 (48)

**Table 2.** Preoperative Diagnosis (n = 6, 160)

	n	%
FAI	2,300	37
Labral pathology	1,520	25
Other	505	8
Degenerative joint disease (Tönnis grade >0)	723	12
Chondral defect/damage	268	4
Peritrochanteric disorders	205	3
Loose or foreign bodies	237	4
Dysplasia	70	1
Iliopsoas tendon pathologic process	40	1
Athletic/sports pubalgia	37	1
Osteonecrosis	37	1
Legg-Calvé-Perthes disease	35	1
Synovial disorder	33	1
Free-vascularized fibular grafting	32	1
Osteochondromatosis	27	0
Post-traumatic cause	22	0
Acetabular pathoanatomy	21	0
Inflammatory arthritis	21	0
AVN	14	0
PVNS	6	0
Ligamentum teres pathologic process	3	0
Capsular adhesions	1	0
Coxa valga	1	0
Exostosis of greater trochanter	1	0
Sacroiliac arthrodesis	1	0

PVNS, pigmented villonodular synovitis.

not having the second procedure defined. We presume that a significant number of these hips presented with a preoperative diagnosis of residual FAI with underresection of either the cam or pincer lesion. Excision of heterotopic ossification (5%) was the next most common procedure. Regarding open procedures, 150 patients (93%) underwent either total hip arthroplasty or a hip resurfacing procedure. The conversion rate to total hip arthroplasty or a resurfacing procedure was 2.4%.

## Discussion

# Review of Literature on Techniques to Minimize Complications and Risks

We subsequently performed a literature review on complications and how to minimize them during hip arthroscopy. Table 5 presents a summary of these pearls and pitfalls in addition to the senior author's recommendations.

*Labral Penetration/Cartilage Scuffing.* Iatrogenic labral penetration most commonly occurs during establishment of the initial portal. Badylak and Keene<sup>19</sup> evaluated 250 consecutive patients who underwent hip arthroscopy and found 50 iatrogenic labral penetrations (20%). Domb et al.<sup>20</sup> recently published an article on 300 consecutive patients undergoing hip arthroscopy and found iatrogenic labral penetration in only 2 patients (0.67%). They proposed careful management of the 14-gauge spinal needle during initial joint access. After, the needle is inserted

**Table 3.** Postoperative Complications (n = 285)

	n	%
НО	49	17
Nerve injury		
Numbness	12	4
Other	39	14
Pudendal	30	11
Sciatic	23	8
Iatrogenic	22	8
Scuffing	20	7
Abdominal fluid extravasation	13	5
Instrument breakage	11	4
Perineal skin damage	10	4
Hematoma		
Excessive bleeding from portals	3	1
Labial hematoma	3	1
Portal hematoma	3	1
Scrotal hematoma	1	0
Thigh hematoma	5	2
Labral damage	4	1
Infection	4	1
Deep vein thrombosis	4	1
Muscle pain	4	1
Femoral neck fracture	3	1
Hip dislocation	3	1
Pulmonary embolus	2	1
Trochanteric bursitis	2	1
Hypothermia	2	1
Septic joint	2	1
Abdominal compartment syndrome	2	1
Technical failure (conversion to open)	1	0
CRPS	1	0
Capsular adhesion	1	0
Hip instability	1	0
Ankle pain	1	0
Hypothermia	1	0
Vascular obstruction of ankle	1	0
Osteonecrosis of femoral head	1	0
Other	1	0
CRPS complex regional pain syndrome: H	) hotorotopic oc	aification

CRPS, complex regional pain syndrome; HO, heterotopic ossification.

Table 4. Reoperations

	n	%
Arthroscopic $(n = 94)$		
Arthroscopic—undefined	76	81
Excision of HO	5	5
Loose body removal	3	3
Capsular plication	2	2
Chondroplasty	2	2
Osteochondroplasty	2	2
Ligamentum teres debridement	1	1
Microfracture	1	1
Revision labral repair	1	1
Synovectomy	1	1
Open $(n = 159)$		
THA	131	82
Resurfacing	11	7
THA or resurfacing (no differentiation)	7	4
Excision of HO	5	3
Arthrotomy	2	1
Capsular repair	1	1
Core decompression	1	1
Open treatment of cam	1	1

HO, heterotopic ossification; THA, total hip arthroplasty.

#### Table 5. Pearls and Pitfalls During Hip Arthroscopy

Pitfalls	Pearls
Femoral head	Place bevel of spinal needle toward femoral head
scuffing	during venting.
	Avoid over-penetration of trocar during insertion.
Anchor	Consider curved drill guides.
penetration of	Perform careful placement of anchors near
cartilage	3-o'clock position.
	Monitor articular cartilage while drilling.
Over-resection	Use intraoperative fluoroscopy to continuously
	measure resection depth, with care not to
	remove >30% during femoral neck
	osteoplasty.
Neurapraxia	Use the lowest amount of traction force necessary
	for adequate distraction.
	Consider placing patient in Trendelenburg
	position to take pressure off perineum.
	Use a well-padded perineal post.
	Avoid entrapment of scrotum and labia during
	traction.
Abdominal	Avoid hip arthroscopy acutely after acetabular
compartment	fracture.
syndrome	Perform iliopsoas fractional lengthening toward
	end of procedure.
	Perform frequent abdominal compartment
	palpation.
	Monitor intraoperative hypotension.
	Avoid high pump pressure.
Iatrogenic hip	Avoid excessive acetabular resection in dysplastic
dislocation	hips.
	Consider capsular plication in patients with
	ligamentous laxity.
_ , ,	Attempt preservation of zona orbicularis.
Femoral neck	Counsel patients on restricted weight bearing
fracture	after femoral neck osteoplasty.
	Avoid >30% resection during femoral neck
	osteoplasty with cortical notching.
AVN of femoral	Take care to avoid excessive traction and
head	intra-articular pressure.
	Carefully avoid lateral epiphyseal vessels.

through the anterolateral portal toward the inferior part of the joint space with the bevel facing toward the femoral head to minimize femoral head scuffing. Once the joint has been vented and maximal distraction achieved, the needle is reinserted with the bevel facing the labrum to minimize the risk of labral penetration. The needle is then inserted further into the joint with the bevel facing the femoral head to avoid any damage to the articular cartilage. Aoki et al.<sup>24</sup> proposed fluoroscopic positioning of the spinal needle anterior to the level of the superior femoral head instead of the clear space to decrease the potential for labral penetration. Similarly, the bevel of the needle is oriented toward the femoral head to avoid articular cartilage damage. In addition, they stated that tactile feedback should be used to determine trocar penetration of the capsule and avoiding overadvancement of the trocar, which can lead to cartilage scuffing of the femoral head. McCarthy and Lee<sup>25</sup> reported a 3% rate of mild chondral scuffing that was

associated with difficult distraction including protrusion deformity and degenerative joint disease.

The senior author's recommendations for avoiding labral penetration/cartilage scuffing are as follows:

- Place the bevel of the spinal needle toward the femoral head during venting.
- Avoid over-penetration of the trocar during insertion.
- Ensure adequate distraction of the joint before insertion of the trocar and camera.

Anchor Penetration of Cartilage. Hernandez and McGrath<sup>26</sup> evaluated 9 fresh-frozen human cadaveric hips to ascertain a "safe angle" for suture anchor insertion to facilitate anchor placement within bone and prevent intra-articular penetration. They developed guidelines for danger angles and safe angles of anchor insertion to improve fixation in bone and lessen intraarticular penetration. They found that along all locations of the bony acetabular rim, the size of the anchor was inversely proportional to the size of the safe angle. They also quantified the distance from the tip of the bony acetabulum to the labral insertion to avoid intraarticular damage with labral repair. Lertwanich et al.<sup>27</sup> created 3-dimensional acetabular models based on computed tomography scans of 20 cadaveric hip specimens. They reported that clock position, drill depth, and rim trimming all had significant effects on the acetabular rim angle (P < .0001). The acetabular rim angle was largest at the 2-o'clock position and smallest at the 3-o'clock position. They concluded that greater drill depths provided smaller rim angles whereas rim trimming provided larger acetabular rim angles. Extra care must be taken when drilling or inserting anchors around the 3-o'clock position. Nho et al.<sup>28</sup> used computed tomographic analysis to evaluate the placement of suture anchors for labral fixation with straight and curved guides. They found that the curved suture anchor guide significantly increased the insertion angle (P = .009) and distance from the articular cartilage to the anchor (P = .003) at the 1-o'clock position. The angle of insertion at the 2- and 3-o'clock positions was greater for the curved suture anchor guide; however, this did not reach statistical significance.

The senior author's recommendations for avoiding anchor penetration of the cartilage are as follows:

- Consider using curved drill guides.
- Perform careful placement of anchors near the 3-o'clock position.
- Monitor the articular cartilage while drilling.

*Under-Correction and Over-Resection.* Under-correction of FAI has been shown to be a common cause of revision hip arthroscopy. Philippon et al.<sup>29</sup> performed a retrospective review of 37 revision hip arthroscopy patients. They

found that 34 patients (95%) had residual FAI and 35 patients (97.2%) had radiographic signs of FAI. Heyworth et al.<sup>30</sup> retrospectively reviewed 24 patients who underwent revision hip arthroscopy and found that 19 patients (79%) had unaddressed or undertreated bony impingement lesions. Over-resection of the femoral cam can result in cortical notching or femoral neck fracture.<sup>13</sup> Wijdicks et al.<sup>31</sup> performed an in vitro biomechanical evaluation of iatrogenic femoral cortical notching and risk of femoral neck fracture. They concluded that 4.0-mm and 6.0-mm cortical notching depths resulted in significant load to failure and energy compared with the intact state. Similarly, Mardones et al.<sup>32</sup> performed a cadaveric study and concluded that resection of up to 30% of the anterolateral quadrant of the head-neck junction did not significantly alter the load-bearing capacity of the proximal part of the femur. Greater than 30% resection significantly decreased the amount of energy required to produce a fracture.

The senior author's recommendations for avoiding under-correction and over-resection are as follows:

- Use intraoperative fluoroscopy to continuously measure the resection depth; obtain multiple fluoroscopic angles to confirm the completion of resection.
- Avoid removal of greater than 30% during femoral neck osteoplasty.

Neurapraxia. Telleria et al.<sup>33</sup> performed intraoperative sciatic nerve monitoring in 60 patients undergoing traction during hip arthroscopy. They found that 35 patients (58%) had intraoperative nerve dysfunction and 4 (7%) sustained a clinical nerve injury. They found that the average traction weight, and not the total traction time, is the greatest risk factor for sciatic nerve dysfunction during hip arthroscopy. The odds of a nerve event increased by 4% with every 0.45kg (1-lb) increase in the traction amount. More recently, Dippmann et al.<sup>34</sup> prospectively reviewed 52 consecutive patients who underwent hip arthroscopy to analyze the rate, pattern, and severity of symptoms of nerve dysfunction postoperatively and to evaluate whether symptoms are related to traction time. They found that 46% of patients reported symptoms of nerve dysfunction within the first 6 weeks after surgery. One year postoperatively, only 18% of patients continued to have symptoms. Similarly, traction time during surgery was not different in patients with and without symptoms of nerve dysfunction. Mei-Dan et al.<sup>35</sup> evaluated 170 patients placed supine in 15° to 20° of Trendelenburg without the use of a perineal post with traction applied. Hip distraction was achieved as a result of the friction between the patient's body and the operating table. No neurapraxia was found in any patient immediately postoperatively, at 1 and 14 days postoperatively, and at 3 and 6 months postoperatively.

The senior author's recommendations for avoiding neurapraxia are as follows:

- Use the lowest amount of traction force necessary for adequate distraction.
- Consider placing the patient in the Trendelenburg position to take pressure off the perineum.
- Use a well-padded perineal post.
- Avoid entrapment of the scrotum and labia during traction.

## **Rare/Catastrophic Complications**

## Abdominal Compartment Syndrome

Several case reports have described fluid extravasation into the abdominal compartment during hip arthroscopy.<sup>12,36-39</sup> Report of death and cardiac arrest due to abdominal compartment syndrome have both been documented. Bartlett et al.<sup>39</sup> presented a case of hip arthroscopy after acetabular fracture for removal of intra-articular fragments. During the procedure, arthroscopic fluid extravasated through the fracture site, resulting in an intra-abdominal compartment syndrome that presented as cardiopulmonary arrest. In this case report, the authors advised avoiding hip arthroscopy in the acute period after acetabular fracture to avoid extravasation. Hypotension appears to be a cardinal sign for increased abdominal pressure, and both careful monitoring by the anesthesiologist and regular abdominal checks by the orthopaedic surgeon should occur throughout the procedure. Kocher et al.<sup>40</sup> conducted a survey of 15 hip arthroscopists and found an approximate prevalence of intra-abdominal fluid extravasation of 0.16%. The mean operative time was 120.2 minutes, with 63% of patients undergoing iliopsoas tenotomy. Among the patients who underwent iliopsoas tenotomy, the complication occurred in 44% at the beginning of the procedure and 4% in the middle of the procedure. Significant risk factors were higher arthroscopic fluid pump pressure and concomitant iliopsoas tenotomy. The authors proposed careful monitoring of the patient's blood pressure and core temperature throughout the procedure. Stafford et al.<sup>41</sup> recently reported mean extravasation of 1,132 mL of irrigation fluid into periarticular tissues. They found a significant correlation between the volume of extravasated fluid and both the length of the operation and the volume of infused fluid used.

The senior author's recommendations for avoiding abdominal compartment syndrome are as follows:

- Avoid hip arthroscopy acutely after acetabular fracture.
- Perform iliopsoas fractional lengthening toward the end of the procedure.
- Perform frequent abdominal compartment palpation.
- Monitor intraoperative hypotension.
- Avoid high pump pressure.

## latrogenic Hip Dislocation

Matsuda<sup>11</sup> presented a case report of an iatrogenic anterior hip dislocation after arthroscopic surgery that involved supranormal hip distraction for extraction of an iatrogenic loose body. Closed dislocation failed to provide adequate reduction, and the patient eventually underwent mini-open capsulorrhaphy, which successfully restored stability. Possible causes for dislocation include iatrogenically caused dysplastic hip with overresection of the acetabular rim and attenuation of the capsule with prolonged traction. Over-resection of the acetabular rim can theoretically convert a normal or over-covered acetabulum to a dysplastic acetabulum with a lateral center-edge angle of less than  $20^{\circ}$ . Ito et al.<sup>42</sup> performed a cadaveric study on the biomechanical importance of the proximal capsule and the zona orbicularis to stability. They found that the zona orbicularis functioned as a "locking ring" around the femoral neck, providing resistance to dislocation.

The senior author's recommendations for avoiding iatrogenic hip dislocation are as follows:

- Avoid excessive acetabular resection in dysplastic hips.
- Consider capsular plication in patients with ligamentous laxity.
- Attempt to preserve the zona orbicularis; if incised, then perform a repair at the conclusion of the procedure.

*Femoral Neck Fracture.* Ayeni et al.<sup>13</sup> presented the first case report of a nondisplaced subcapital femoral neck fracture 5 weeks postoperatively from hip arthroscopy with femoral neck osteoplasty. Postoperative radiographs confirmed appropriate resection; however, the patient did report aggressive weight-bearing activities against recommendations. The fracture was treated with open reduction—internal fixation.

The senior author's recommendations for avoiding femoral neck fracture are as follows:

- Counsel patients on restricted weight bearing after femoral neck osteoplasty.
- Avoid greater than 30% resection during femoral neck osteoplasty with cortical notching or irregularities of the burred region.

*Avascular Necrosis of Femoral Head.* Avascular necrosis (AVN) of the femoral head has been reported in several case reports in the literature. In both reports reviewed in this study, the presumed cause of iatrogenic AVN was increased traction time and/or increased intraarticular pressure.<sup>43,44</sup> Factors linked to AVN after hip arthroscopy include distraction, partial capsulectomy, and insult to the lateral epiphyseal branch of the medial femoral circumflex artery.<sup>10</sup> The lateral synovial fold is a reliable landmark used in hip arthroscopy to identify the branches of the medial femoral circumflex artery. The lateral extent of femoral osteochondroplasty should terminate just before this fold.<sup>17</sup>

The senior author's recommendations for avoiding AVN of the femoral head are as follows:

- Take care to avoid excessive traction and intraarticular pressure.
- Carefully avoid the lateral epiphyseal vessels during femoral neck osteoplasty.

#### Limitations

Limitations of this systematic review include selection bias based on our search criteria. Most studies are retrospective in nature. Most of the studies reported are from high volume hip arthroscopy surgeons, therefore, the possibility of an underestimation of complications rates compared to general orthopedic surgeons may occur. While we presented the senior author's recommendations, this is an inherent form of bias for the reader. Additionally, surgeons may classify preoperative diagnoses and operative procedures differently, which may introduce systematic errors when aggregating data.

## Conclusions

Overall, primary hip arthroscopy is a successful procedure with low rates of major (0.41%) and minor (4.1%) complications. The reoperation rate was 4.03% in our review. There is admittedly a learning curve to performing hip arthroscopy, and we present a systematic review of the complications and how to minimize these complications with careful technique and planning.

#### References

- 1. Myers SR, Eijer H, Ganz R. Anterior femoroacetabular impingement after periacetabular osteotomy. *Clin Orthop Relat Res* 1999;363:93-99.
- **2.** Ganz R, Gill TJ, Gautier E, Ganz K, Krugel N, Berlemann U. Surgical dislocation of the adult hip a technique with full access to the femoral head and ace-tabulum without the risk of avascular necrosis. *J Bone Joint Surg Br* 2001;83:1119-1124.
- **3.** Guanche CA, Bare AA. Arthroscopic treatment of femoroacetabular impingement. *Arthroscopy* 2006;22:95-106.
- 4. Sampson TG. Arthroscopic treatment of femoroacetabular impingement: A proposed technique with clinical experience. *Instr Course Lect* 2006;55:337-346.
- 5. Sampson TG. Arthroscopic treatment of femoroacetabular impingement. *Am J Orthop* 2008;37:608-612.
- 6. Philippon MJ, Schenker ML. Arthroscopy for the treatment of femoroacetabular impingement in the athlete. *Clin Sports Med* 2006;25:299-308. ix.
- 7. Byrd JW. The role of hip arthroscopy in the athletic hip. *Clin Sports Med* 2006;25:255-278. viii.
- 8. Bardakos NV, Vasconcelos JC, Villar RN. Early outcome of hip arthroscopy for femoroacetabular impingement: The

role of femoral osteoplasty in symptomatic improvement. *J Bone Joint Surg Br* 2008;90:1570-1575.

- **9.** Bozic KJ, Chan V, Valone FH III, Feeley BT, Vail TP. Trends in hip arthroscopy utilization in the United States. *J Arthroplasty* 2013;28:140-143 (suppl).
- **10.** Sampson TG. Complications of hip arthroscopy. *Clin Sports Med* 2001;20:831-835.
- 11. Matsuda DK. Acute iatrogenic dislocation following hip impingement arthroscopic surgery. *Arthroscopy* 2009;25: 400-404.
- **12.** Fowler J, Owens BD. Abdominal compartment syndrome after hip arthroscopy. *Arthroscopy* 2010;26:128-130.
- **13.** Ayeni OR, Bedi A, Lorich DG, Kelly BT. Femoral neck fracture after arthroscopic management of femoroacetabular impingement: A case report. *J Bone Joint Surg Am* 2011;93:e47.
- 14. Salvo JP, Troxell CR, Duggan DP. Incidence of venous thromboembolic disease following hip arthroscopy. *Orthopedics* 2010;33:664.
- **15.** Bushnell BD, Dahners LE. Fatal pulmonary embolism in a polytraumatized patient following hip arthroscopy. *Orthopedics* 2009;32:56.
- 16. Gedouin JE, May O, Bonin N, et al. Assessment of arthroscopic management of femoroacetabular impingement. A prospective multicenter study. *Orthop Traumatol Surg Res* 2010;96:S59-S67 (suppl).
- 17. Ilizaliturri VM Jr. Complications of arthroscopic femoroacetabular impingement treatment: A review. *Clin Orthop Relat Res* 2009;467:760-768.
- Clarke MT, Arora A, Villar RN. Hip arthroscopy: Complications in 1054 cases. *Clin Orthop Relat Res* 2003;406: 84-88.
- **19.** Badylak JS, Keene JS. Do iatrogenic punctures of the labrum affect the clinical results of hip arthroscopy? *Arthroscopy* 2011;27:761-767.
- 20. Domb B, Hanypsiak B, Botser I. Labral penetration rate in a consecutive series of 300 hip arthroscopies. *Am J Sports Med* 2012;40:864-869.
- **21.** Randelli G, Romano CL. Prophylaxis with indomethacin for heterotopic ossification after Chiari osteotomy of the pelvis. *J Bone Joint Surg Am* 1992;74:1344-1346.
- 22. Bedi A, Zbeda RM, Bueno VF, Downie B, Dolan M, Kelly BT. The incidence of heterotopic ossification after hip arthroscopy. *Am J Sports Med* 2012;40:854-863.
- **23.** Harris JD, McCormick FM, Abrams GD, et al. Complications and reoperations during and after hip arthroscopy: A systematic review of 92 studies and more than 6,000 patients. *Arthroscopy* 2013;29:589-595.
- 24. Aoki SK, Beckmann JT, Wylie JD. Hip arthroscopy and the anterolateral portal: Avoiding labral penetration and femoral articular injuries. *Arthrosc Tech* 2012;1:e155-e160.
- 25. McCarthy JC, Lee JA. Hip arthroscopy: Indications, outcomes, and complications. *Instr Course Lect* 2006;55:301-308.
- **26.** Hernandez JD, McGrath BE. Safe angle for suture anchor insertion during acetabular labral repair. *Arthroscopy* 2008;24:1390-1394.
- 27. Lertwanich P, Ejnisman L, Torry MR, Giphart JE, Philippon MJ. Defining a safety margin for labral suture anchor insertion using the acetabular rim angle. *Am J Sports Med* 2011;39:111S-116S (suppl).

- **28.** Nho SJ, Freedman RL, Federer AE, et al. Computed tomographic analysis of curved and straight guides for placement of suture anchors for acetabular labral refixation. *Arthroscopy* 2013;29:1623-1627.
- 29. Philippon MJ, Schenker ML, Briggs KK, Kuppersmith DA, Maxwell RB, Stubbs AJ. Revision hip arthroscopy. *Am J Sports Med* 2007;35:1918-1921.
- **30.** Heyworth BE, Shindle MK, Voos JE, Rudzki JR, Kelly BT. Radiologic and intraoperative findings in revision hip arthroscopy. *Arthroscopy* 2007;23:1295-1302.
- **31.** Wijdicks CA, Balldin BC, Jansson KS, Stull JD, LaPrade RF, Philippon MJ. Cam lesion femoral osteoplasty: In vitro biomechanical evaluation of iatrogenic femoral cortical notching and risk of neck fracture. *Arthroscopy* 2013;29:1608-1614.
- **32.** Mardones RM, Gonzalez C, Chen Q, Zobitz M, Kaufman KR, Trousdale RT. Surgical treatment of femoroacetabular impingement: Evaluation of the effect of the size of the resection. *J Bone Joint Surg Am* 2005;87:273-279.
- **33.** Telleria JJ, Safran MR, Harris AH, Gardi JN, Glick JM. Risk of sciatic nerve traction injury during hip arthroscopy—Is it the amount or duration? An intraoperative nerve monitoring study. *J Bone Joint Surg Am* 2012;94:2025-2032.
- **34.** Dippmann C, Thorborg K, Kraemer O, Winge S, Holmich P. Symptoms of nerve dysfunction after hip arthroscopy: An under-reported complication? *Arthroscopy* 2014;30:202-207.
- **35.** Mei-Dan O, McConkey MO, Young DA. Hip arthroscopy distraction without the use of a perineal post: Prospective study. *Orthopedics* 2013;36:e1-e5.
- Ladner B, Nester K, Cascio B. Abdominal fluid extravasation during hip arthroscopy. *Arthroscopy* 2010;26: 131-135.
- **37.** Bardakos NV, Papavasiliou AV. Death after fluid extravasation in hip arthroscopy. *Arthroscopy* 2012;28:1584. author reply 1584.
- **38.** Sharma A, Sachdev H, Gomillion M. Abdominal compartment syndrome during hip arthroscopy. *Anaesthesia* 2009;64:567-569.
- **39.** Bartlett CS, DiFelice GS, Buly RL, Quinn TJ, Green DS, Helfet DL. Cardiac arrest as a result of intraabdominal extravasation of fluid during arthroscopic removal of a loose body from the hip joint of a patient with an acetabular fracture. *J Orthop Trauma* 1998;12:294-299.
- **40.** Kocher MS, Frank JS, Nasreddine AY, et al. Intraabdominal fluid extravasation during hip arthroscopy: A survey of the MAHORN group. *Arthroscopy* 2012;28: 1654-1660.e2.
- **41.** Stafford GH, Malviya A, Villar RN. Fluid extravasation during hip arthroscopy. *Hip Int* 2011;21:740-743.
- **42.** Ito H, Song Y, Lindsey DP, Safran MR, Giori NJ. The proximal hip joint capsule and the zona orbicularis contribute to hip joint stability in distraction. *J Orthop Res* 2009;27:989-995.
- **43.** Sener N, Gogus A, Akman S, Hamzaoglu A. Avascular necrosis of the femoral head after hip arthroscopy. *Hip Int* 2011;21:623-626.
- 44. Scher DL, Belmont PJ Jr, Owens BD. Case report: Osteonecrosis of the femoral head after hip arthroscopy. *Clin Orthop Relat Res* 2010;468:3121-3125.